# **Techniques of conventional and off-pump CABG**



Dongguk Univ. Ilsan Hospital  
Department of Thoracic & cardiovascular surgery  
Jae Hang Lee

# Introduction

- **Conventional CABG**
- **On-pump beating CABG**
- **Off-pump CABG**

# Conventional CABG



# Conventional CABG



- **Use of cardiopulmonary bypass**
- **Use of cardioplegia**
  - Arrested heart
- **Hypothermia**
  - Fibrillated heart
- **Free graft >> composite graft or in-situ graft**



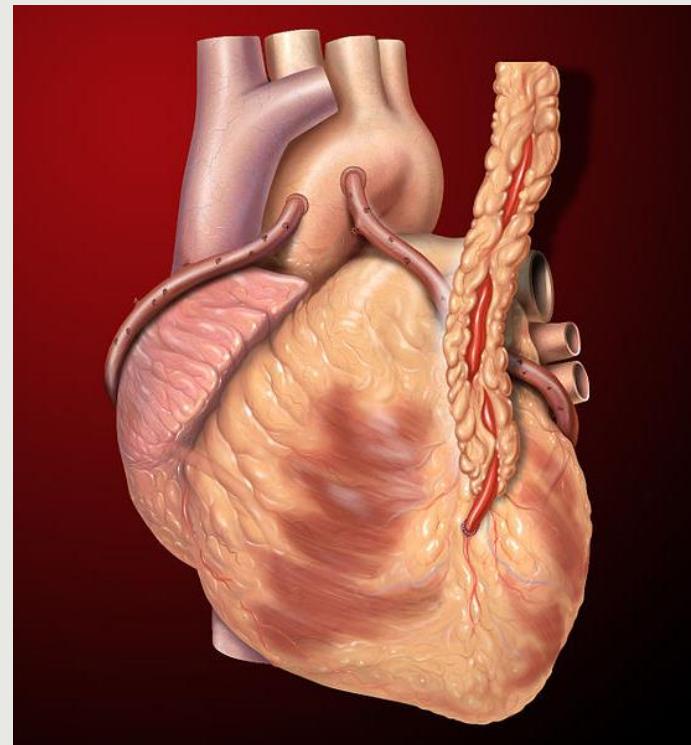

# Conventional CABG

- **Optimal operative conditions**
  - *Bloodless, motionless...*
- **CPB related complications**
  - Systemic inflammatory response
  - Increased bleeding risk
  - Increased neurologic deficit
  - .....

# Prevention of neurologic Cx

- **Mechanisms of cerebral injury**
  - Hypoperfusion
  - Micro- and macroemboli
  - Inflammatory response
- **Risk factors**
  - Old age, previous CVA..
  - Calcified ascending aorta
  - Carotid stenosis

# Evaluation of ascending aorta



- Chest X-ray
- CAG
- Chest CT or CT angiography
- Epiaortic scan



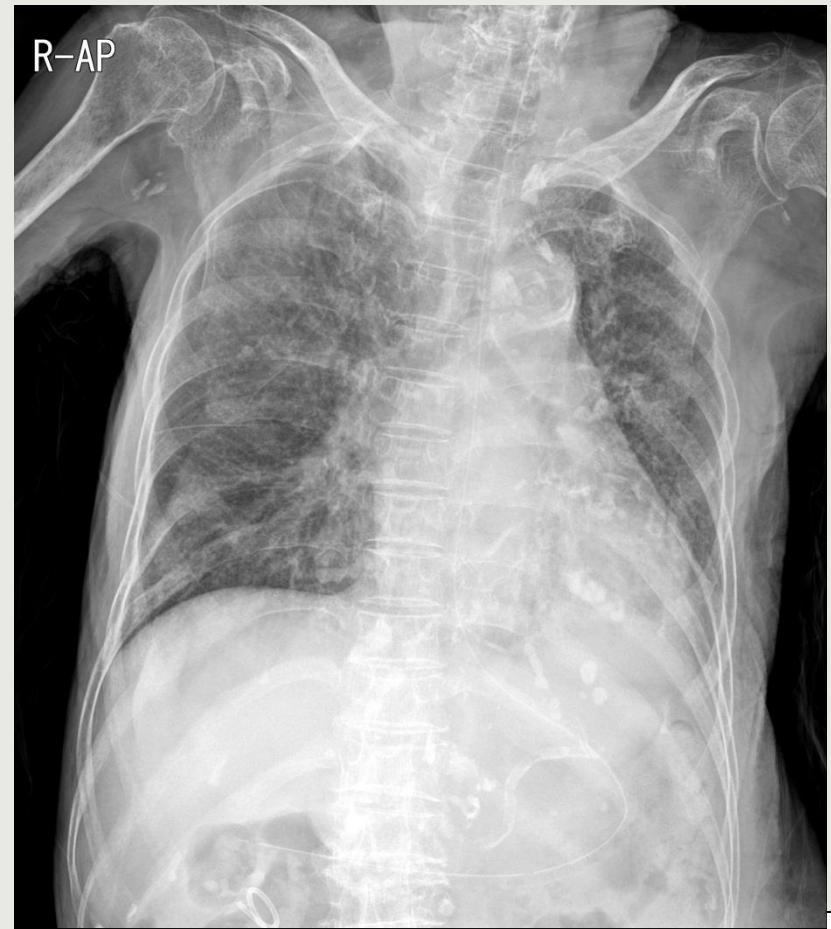

# Evaluation of carotid artery

- Carotid US

경동맥초음파검사(Carotid IMT)

검사  
자 정경은

동맥파형 검사

검사  
자 정희진

경동맥초음파검사(Carotid IMT)

내막-중막 두께(Intima-media thickness)

오른쪽(Right) 1.04 mm

왼쪽(Left) 0.71 mm

동맥경화반(Plaque)

없음

Summary

RT BULB 2.6mm plaque

LT BULB-ICA2,3-4,1mm plaque

있으며 bulb-ICA는 80% 정도

stenosis 관찰되며

224,70cm/sec 으로 flow

acceleration있음

있음

오른쪽

왼쪽

동맥파형 검사

ABI

오른쪽(Right) 0.70

Summary

baPWV(Rt/Lt) 1302/1060

(1201, +8%/-12%)

WC:92

왼쪽(Left) 0.58

PWV(액파속도)

정상범위

비정상 범위

Conclusion

# Ascending aorta manipulation



- **Meticulous palpation of aortic wall**
  - SBP < 50~60mmHg
- ***If) no bleeding after aortotomy..??***  
→ ***presence of soft atheroma***
- **Epicardial scan**

# Ascending aorta manipulation

- **Hostile ascending aorta**
  - Off-pump technique
  - On-pump beating technique
  - Fibrillating heart
  - Femoral or axillary or innominate cannulation
  - Avoid partial clamping for graft anastomosis
    - In-situ graft >> free graft
    - Proximal sealing system (Heartstring® device)

# Proximal sealing system (Heartstring® device)

# Cannulation



- **Arterial cannulation**
  - Ascending aorta
  - Femoral or axillary or innominate cannulation
- **Venous cannulation**
  - Single cannula (two-stage cannula)
  - Bicaval cannulation (combined procedure, ex. Ischemic MR)
- **LV vent catheter insertion**

# Cardioplegia (1)



- Antegrade infusion
  - *via root cannula*
  - Caution of AR, heart elevation
    - LV dilatation & perfusion pr.↓↓
- Retrograde infusion
  - *via coronary sinus (retrograde CPS cannula)*
  - 150~200cc/min, < 40mmHg
  - Back-flushing

# Cardioplegia (2)

- **Blood cardioplegia**
- **Crysalloid cardioplegia**
  - HTK solution (Custodiol®)

# Main procedure – anastomosis (1)

- **Coronary exposure**
  - Hand, gauze, spongy stick.. : 2<sup>nd</sup> assistant
  - Use of stabilizer
- **Decision of graft configuration & length**
  - After blood filling inside heart

→ Prevention of graft kinking or stretching

# Main procedure – anastomosis (2)

- **Prevention of air embolism**
  - Avoid of excessive venting
  - Avoid of high CO<sub>2</sub> blowing
  - Deairing before graft anastomosis

# **On-pump beating CABG**



# On-pump beating CABG

- Conventional CABG → off-pump CABG

# On-pump beating CABG

- **Controlled CPB drainage**
  - Avoid of flattened heart
  - Avoid of LV dilatation
- **Controlled body temperature**
  - Prevention of ventricular fibrillation
  - Shorten the duration of CPB

# Off-pump CABG (OPCAB)



# OPCAB vs ONCAB

# Off-pump CABG



- **Prevent complication caused by CPB**
  - Avoid inflammatory response
  - Reduce myocardial injury
  - Reduce cerebral injury
  - Reduce renal injury
  - Reduce atrial fibrillation
  - Reduce transfusion, hospitalization time, cost
- .....
- But technically more demanding

# General consideration



- **Heparinization**
  - 1.5~2.0mg /kg
  - ACT > 300sec
- **Maintain body temperature**
  - Prevention of ventricular arrhythmia
  - blanket, warm saline, OR temperature ↑....
- ***Co-operation with anesthesiologist..!!!!***

# Monitoring

- **ECG, ABP, CVP, PAP, SaO<sub>2</sub>**
  - Swan-Ganz cath
  - 5-lead ECG
- **TEE**
  - RWMA, contractility, MR grade
- **Cerebral oxymeter**

# V/S maintenance during OPCAB

- **BP ↓ & PAP ↓**
  - Trendelenbrg position
  - Volume loading, vasoconstrictor..
- **BP ↓ & PAP ↑**
  - Heart reposition & rest
  - Intracoronary shunt
  - Avoid repeated positive inotropes
  - Consider CPB

# Conversion to ONCAB

- **Unstable V/S**
- **Myocardial ischemia**
- **Cardiac arrest**
- **Inadequate anastomosis**
- **Diffuse calcified arteries & Intramyocardial vessels**
- ***surgical failure (X), modification (O)***

# Exposure of coronary arteries

- LAD
  - Gauze or glove ball at posterior pericardium
  - Stabilizer only
- OM & PLb
  - Apical suction device
  - Deep pericardial suture
- PDA
  - Suction device at apex or acute margin

# Coronary anastomosis – end to side

- **Parallel anastomosis**
  - “cobra head”
  - 12-14 stitch
- **Perpendicular anastomosis**
  - Small arteriotomy ( < 3 - 4mm)
  - 8-10 stitch

# Coronary anastomosis – side to side

- **Parallel anastomosis**
  - Ex) LITA – **D-** LAD
- **Perpendicular anastomosis**
  - Ex) composite graft – **OM** – PDA
  - **Short arteriotomy..!!!!**
    - Prevent sea-gull effect
  - **Diamond shape & transverse shape**

# ONCAB vs OPCAB..????



***No shame in using CPB***

**We are CARDIAC SURGEONS**

**Thank you for your attention~!**

